ON CERTAIN GONADIAL ABNORMALITIES MET WITH IN THE INDIAN OIL SARDINE SARDINELLA LONGICEPS VAL.*

By P. BENSAM**

Central Marine Fisheries Research Institute

HERMAPHRODITISM as an abnormal phenomenon has been recorded among many Indian fishes (Chacko and Krishnamoorthy, 1949; Nayak, 1959; Prabhu and Antony Raja, 1959; Raju, 1960; Rao, 1962; Thomas and Raju, 1962 and Antony Raja, 1963). Certain other abnormalities such as parasitized ovary have also been described (Raju, op. cit., and Annigeri, 1961). In the course of studying the matu-rity and spawning of the oil sardine from the landings at Cannanore, five instances of deviation from the normal gonadial set-up have been met with, and since these appear to be the first record of the kind in the oil sardine they have been described in the present note.

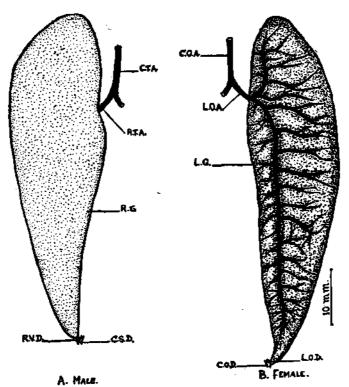

FIG. 1. Ventral views of the typical gonadial set-up in male and female Sardinella longiceps. C.T.A. Common testicular artery, C.O.A. Common ovarian artery, C.S.D. Common seminal duct, C.O.D. Common oviduct, L.O.A. Left ovarian artery, L. G. Left gonad, L.O.D. Left oviduct, R. G. Right gonad, R.T.A. Right testicular artery, R.V.D. Right vas deferens. (same lettering for other figures).

*Published with the kind permission of the Director, Central Marine Fisheries Research Institute. **Present address : Central Marine Fisheries Research Centre, Cannanore

P. BENSAM

The normal gonads in S.longiceps (Fig. 1) are paired organs lying in the body cavity suspended by the peritonial membrane. They are supplied by the gonadial artery which bifurcates to form the right and left testicular or ovarian arteries as the case may be, each running a length of about 2 mm. laterally and then entering the right and the left testis or ovary respectively. The vas deferens is a slender duct lying on the posterior midventral side of each testis. In the female the posterior part of the ovary itself functions as the oviduct. The two gonoducts unite proximally to form a common seminal duct in the male and a common oviduct in the female, which opens outside by the genital opening. The genital opening in the male is situated on a muscular papilla and in the female on a membraneous papilla. George (1959) found these externally visible genital papillae in the cloacal region as useful in differentiating the sexes. The right and left gonads are similar to each other but for the fact that in the female the left gonad may be slightly larger than the right one. For a comparative appraisal of the measurements of the abnormal gonads with those of the normal ones from fish of the same size range, reference may be made to Table 1.

MALE WITH VESTIGEAL RIGHT GONAD

Although slightly dissimilar gonads have been encountered in the male occasionally, a great disparity in size as recorded in this case (Fig. 2) has not hitherto been

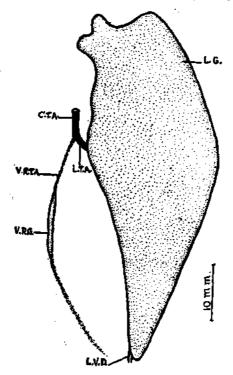

FIG. 2. Vestigeal right gonad in male (Ventral view). L.T.A. Left testicular artery, L.V.D. Left vas deferens, V.R.G. Vestigeal right gonad, V.R.T.A. Vestigeal right testicular artery.

136

observed. In this specimen the left gonad has developed normally, measuring 60 mm.¹ long and 19 mm. broad (at the broadest region) and is in maturity stage² between V and VI. It is supplied by the left testicular artery and its seminal duct opens out independently. On the other hand the right gonad is vestigeal being represented by a thin whitish tissue attached to the body wall and measuring 11 mm. in length and 1.5 mm. in breadth. The right gonadial artery supplying this vestige is also highly atrophied, being represented by a thin membraneous strand attached to the body wall.

MALE WITH GONADS FUSED ANTERIORLY

In the present case (Fig. 3) fusion of the two gonads has taken place at the region of bifurcation of the common testicular artery, and extending for about 4 mm. The

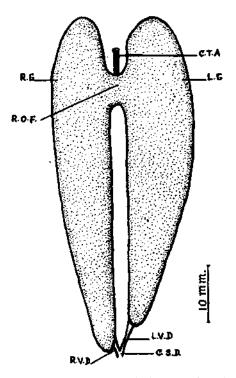

FIG. 3. Gonads in male fused anteriorly (ventral view). R.O.F. Region of testicular fusion.

two gonads are thus attached directly to the common testicular artery due to the absence of the right and left testicular arteries. Apart from this the gonads are normal in all other aspects.

¹Measurements of the gonads mentioned in the paper were made on specimens preserved

in 5% formalin. *Maturity stages have been determined based on the key adopted by the International Council

FEMALE WITH GONADS FUSED POSTERIORLY

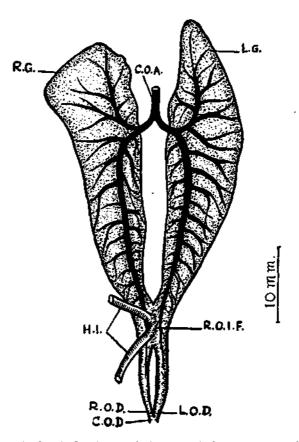

In this case a distinct fusion of the two gonads has occurred behind the middle region (Fig. 4). The fusion extends for a length of about 4 mm., and posterior to the

FIG. 4. Gonads in female fused posteriorly (ventral view). H.I. Hind intestine, R.O.D. Right oviduct. R.O.I.F. Region of ovario-intestinal fusion.

region of fusion the gonads lie 1.5 mm. apart and are normal but for the fact that they are very thin. However, the more remarkable aspect of the specimen is that a portion of the hind intestine lying close to the region of the ovarian fusion has amalgamated with this so as to form an ovario-intestinal complex.

FEMALE WITH ATROPHIED LEFT GONAD

Although the left gonad may sometimes be slightly larger than the right one in the female, the absence of any one of the gonads has not so far been recorded. In this specimen (Fig. 5) the right gonad is well developed, measuring 52.5 mm. in length

GONADIAL ABNORMALITIES IN THE OIL SARDINE

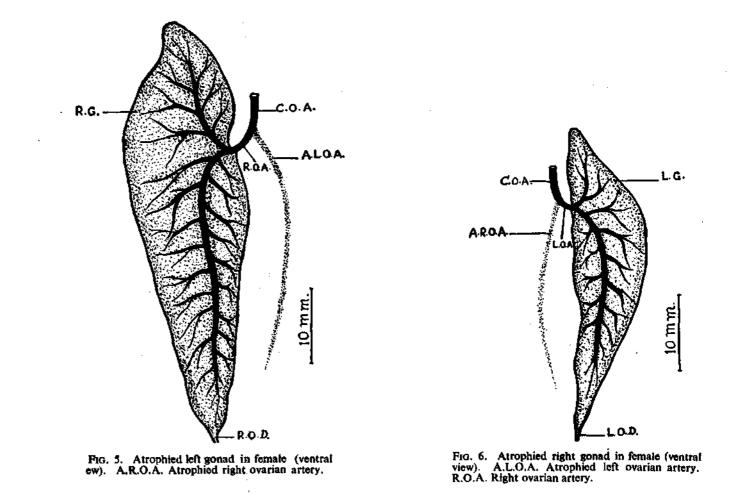

139

P. BENSAM

and 14 mm. in breadth (at the broadest region) and is in maturity stage between V and VI. The right ovarian artery is also normal and the right oviduct opens out independently. On the other hand the left gonad has completely atrophied, not even represented by a vestige. All that is present on the left side is the atrophied left gonadial artery appearing as a thin membraneous strand attached to the body wall.

FEMALE WITH ATROPHIED RIGHT GONAD

Exactly opposite to the condition observed in the previous case, in the present specimen the left gonad has developed normally and is in partly spent condition (VI b). The right gonad has completely atrophied (Fig. 6), not even represented by a vestige, its artery being reduced to a thin strand-like membrane.

SUMMARY

Five instances of gonadial abnormalities are recorded in the Indian oil sardine *Sardinella longiceps* Val. and are described in the paper.

ACKNOWLEDGEMENTS

My grateful thanks are due to Mr. P. T. Thomas, Assistant Research Officer, C.M.F.R.I., for kindly going through the manuscript and offering suggestions for improvement.

REFERENCES

- ANNIGERI, G. G. 1961. A viviparous nematode, Philometra sp. in the ovaries of Otolithus argenteus (Cuvier). J. Mar. biol. Ass. India, 3: 263-65.
- ANTONY RAJA, B. T. 1963. An instance of hermaphroditism in the Indian oil sardine Sardinella longiceps (Cuv. and Val.). (in press).
- CHACKO, P. I. AND B. KRISHNAMOORTHY. 1949. Hermaphroditism in the Indian shad Hilsa ilisha (Ham.) Proc. 36th Indian Sci. Cong., 167.
- GEORGE, K. C. 1959. A method for distinguishing the sex of the oil sardine Sardinella longiceps Val. in the field. Indian J. Fish., 6(2): 322-26.
- LOVERN, J. A. AND H. WOOD. 1937. Variations in the chemical composition of the herring. J. Mar. Biol. Ass. U.K., 22: 281-293.
- NAYAK, P. D. 1959. Occurrence of hermaphroditism in Polynemus heptadactylus Cuv. and Val. J. Mar. biol. Ass. India, 1(2): 257-68.
- PRABHU, M. S. AND B. T. ANTONY RAJA. 1959. An instance of hermaphroditism in the Indian mackerel Rastrelliger canagurta (Cuvier). Curr. Sci., 28(2): 73-74.
- RAJU, G. 1960. A case of hermaphroditism and some other abnormalities in the skipjack Katsuwonus pelamis (Linnaeus). J. Mar. biol. Ass. India, 2(1): 95-102.
- RAO, RAMAMOHANA, V. 1962. A note on a hermaphroditic gonad in the Indian mackerel Rastrelliger canagurta (Cuvier). Ibid., 4(2): 241-43.
- THOMAS, P. T. AND G. RAJU, 1962. Gonadial abnormalities in scombroid fishes. Symposium on Scombroid Fishes. Marine Biological Association of India, Mandapam Camp, Jan. 1962 (in press).

.

| Date of record | Description of specimen | Total length mm. | Weight gm. | Measurements of the gonad | | | | | |
|----------------|---|------------------------|------------|---------------------------|------|--------------------------------------|------|--------------|------|
| | | | | Length mm. | | Breadth at broadest region mm. | | Maturity | |
| | | | | Right | left | Right | left | Right | left |
| _ | Normal male | 168 | 46 | 60 | 61 | 17 | 16 | VIb | VIb |
| | Normal female | 159 | 38 | 51 | 49 | 9 | n | IV | IV |
| 4-9-1961 | Male with vestigeal right gonad | 161 | 38 | 11 | 60 | 1.5 | 19 | _ | V-V) |
| 22-9-1961 | Male with gonads fused ante- riorly | 182 | \$5 | 58 | 54,5 | 10 | 10 | VIb | VIÞ |
| Do. | Female with gonads fused pos- teriorly | 170 | 45 | 48 | 52 | 8.5 | 9.5 | IV | I۷ |
| 4-9-1961 | Female with atrophied left gonad | 159 | 39 | 52.5 | — | 14 | _ | V-V I | _ |
| 23-7-1962 | Female with atrophied right gonad | 147 | 26,5 | - | 40.5 | _ | 9 | - | VIb |

.

TABLE 1

Comparison of the measurements of abnormal gonads with those of normal gonads

ī.